What Tricuspid Valve leaflets?

Sept/Posterior & Anterior

What Pressure can be calculated?

RVSP



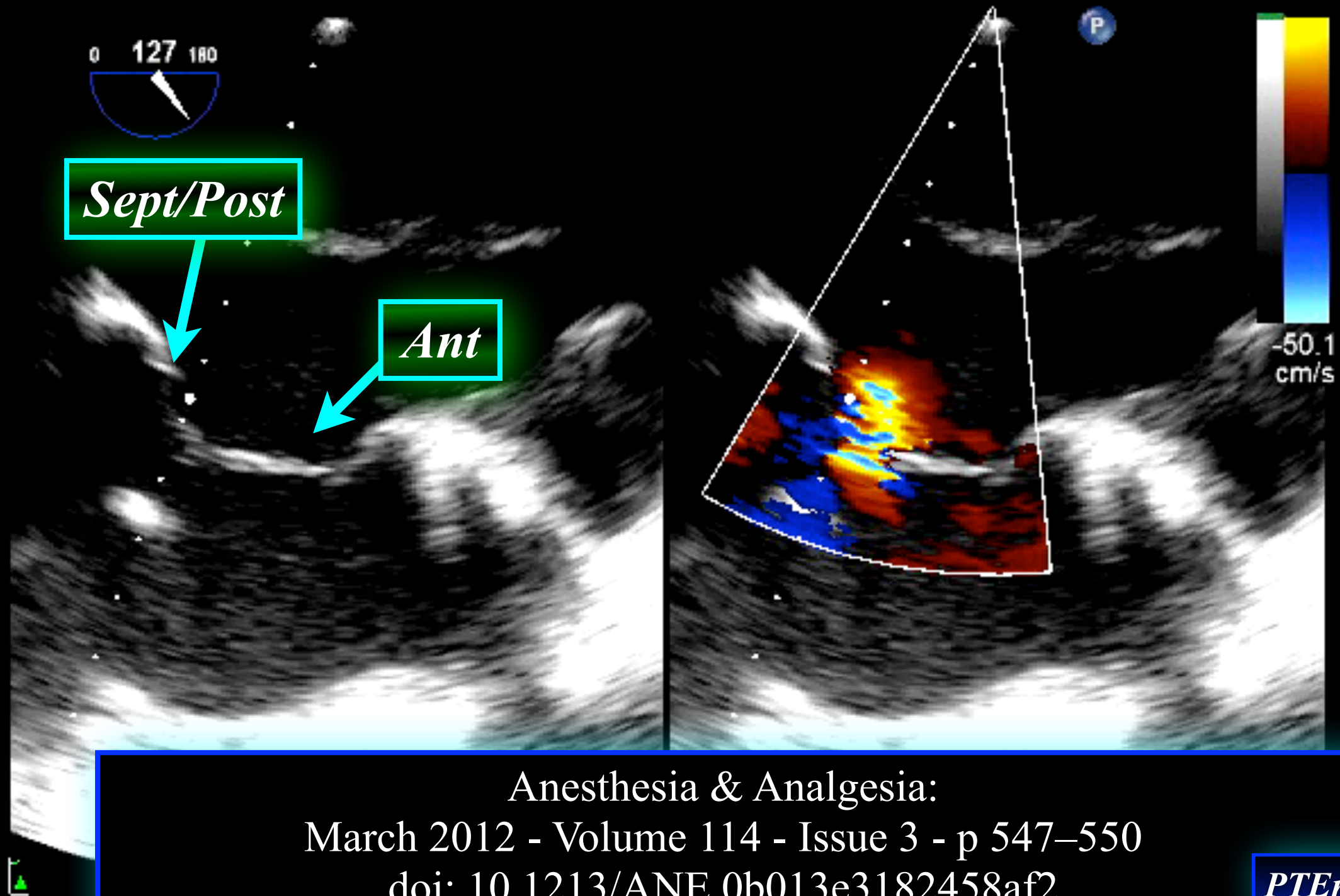

Anesthesia & Analgesia:

March 2012 - Volume 114 - Issue 3 - p 547–550

doi: 10.1213/ANE.0b013e3182458af2

Cardiovascular Anesthesiology: Echo Didactics

PTEmasters.com

ME 4C view

A/P

S



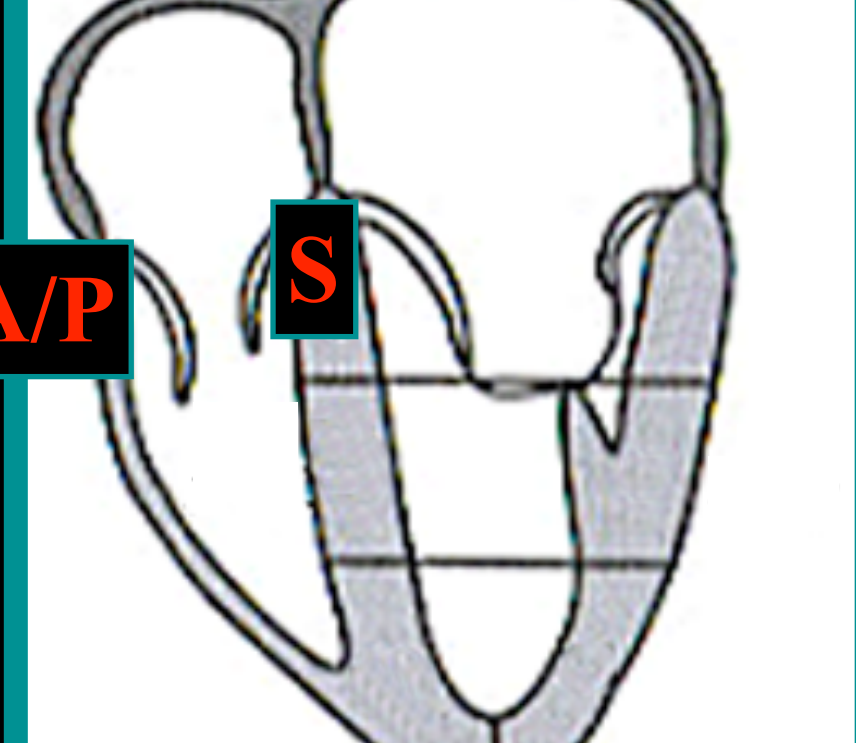

ME 4 Chamber View

A/P

S



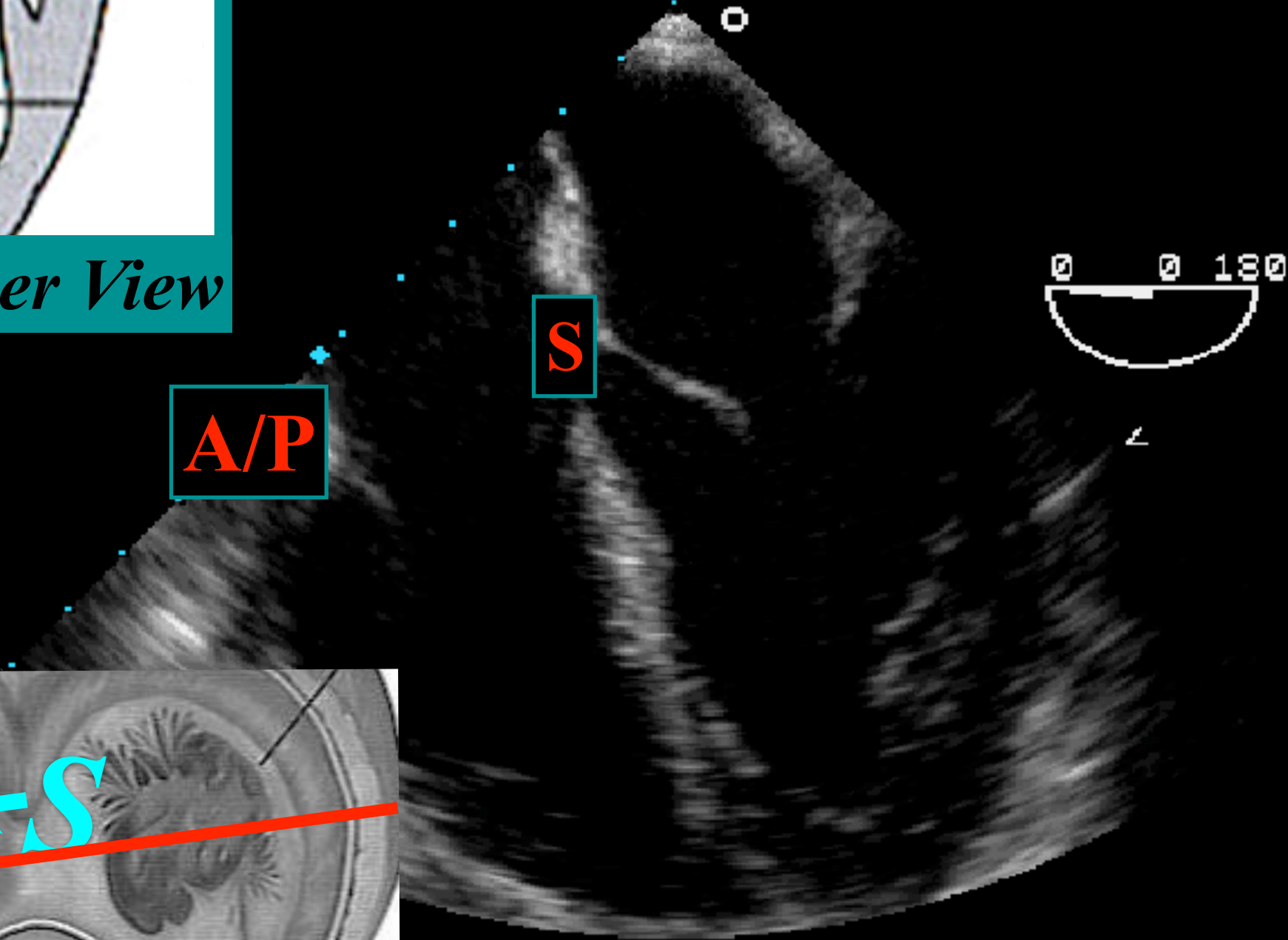

P

S

A



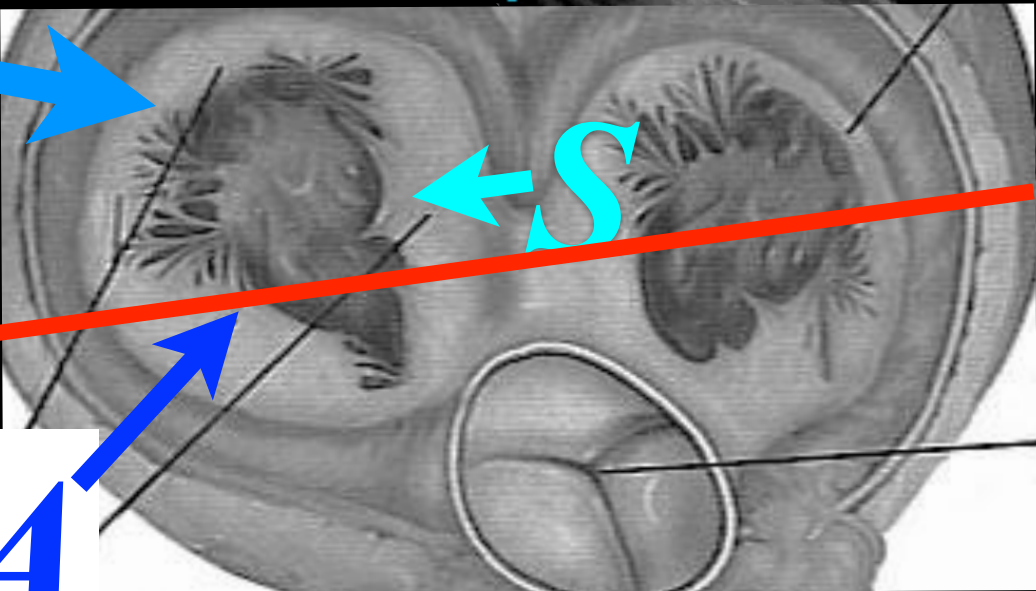

Coronary Sinus



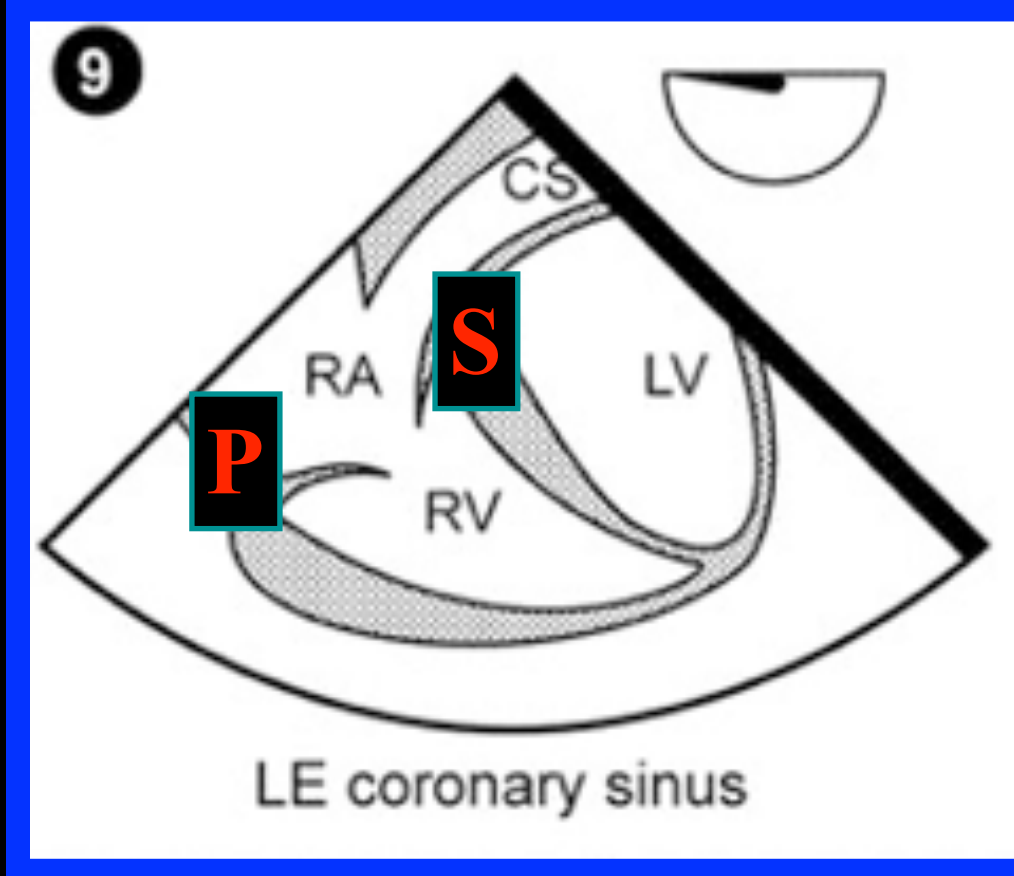

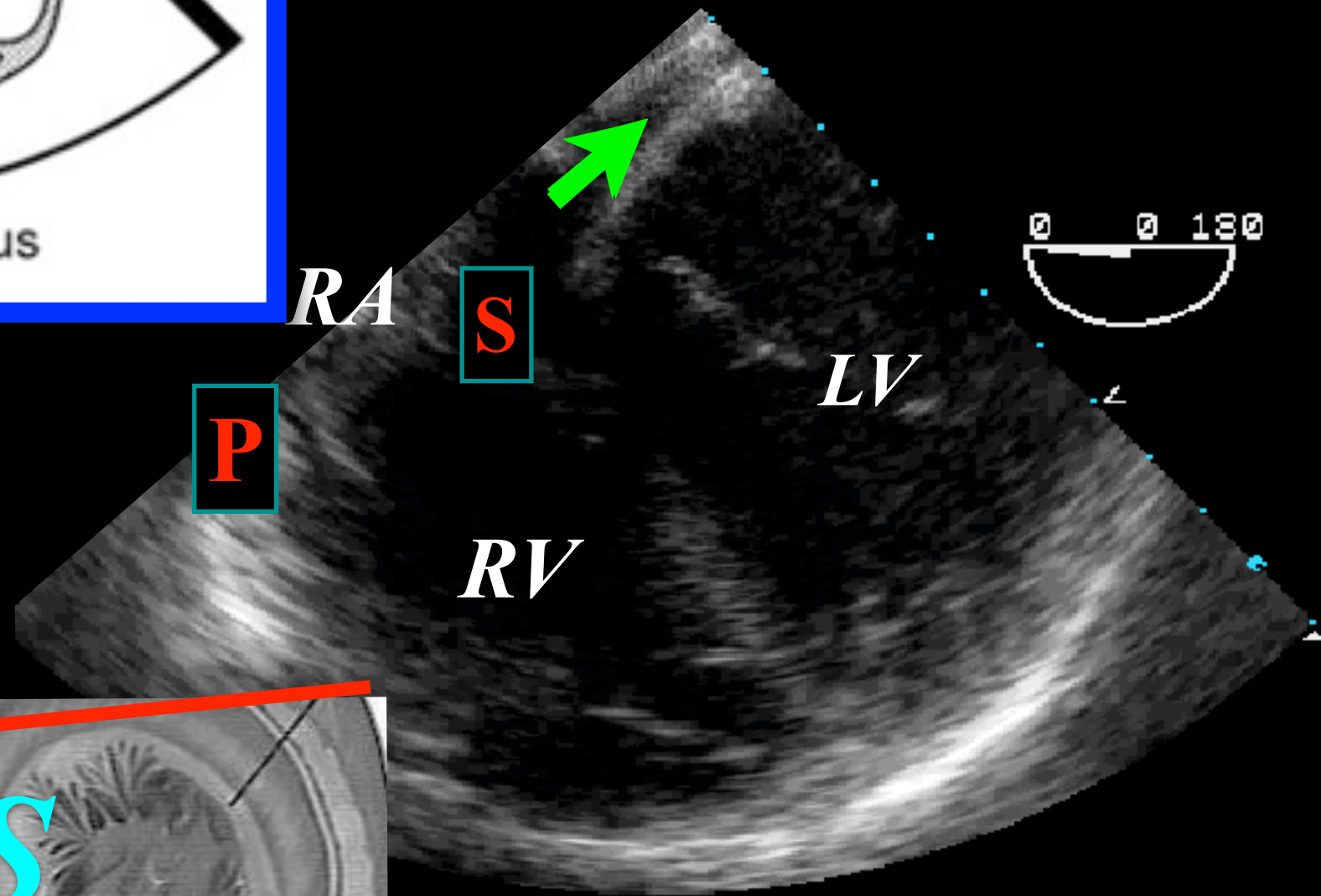

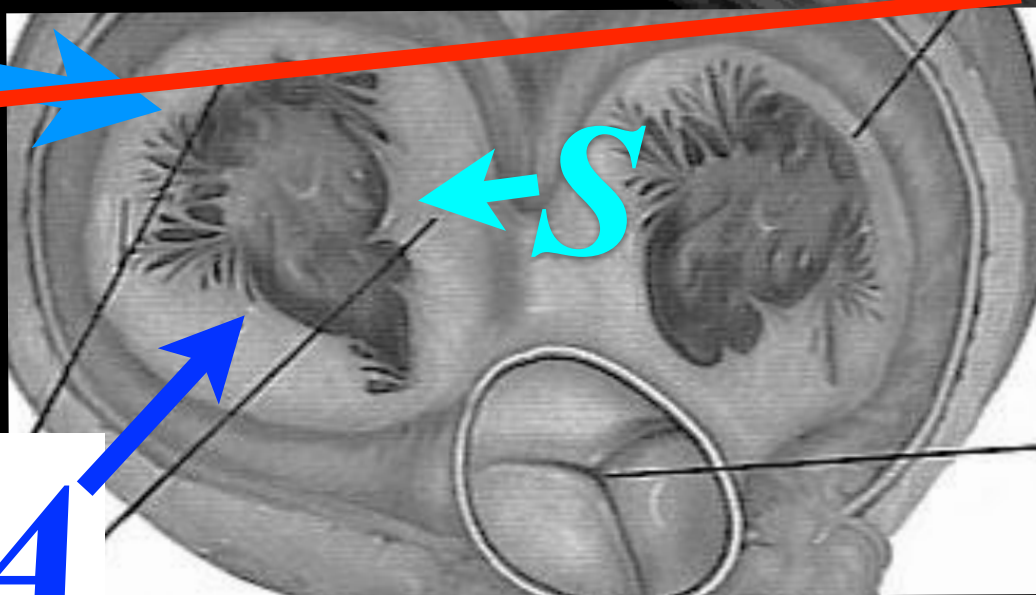

ME 5-Camber View

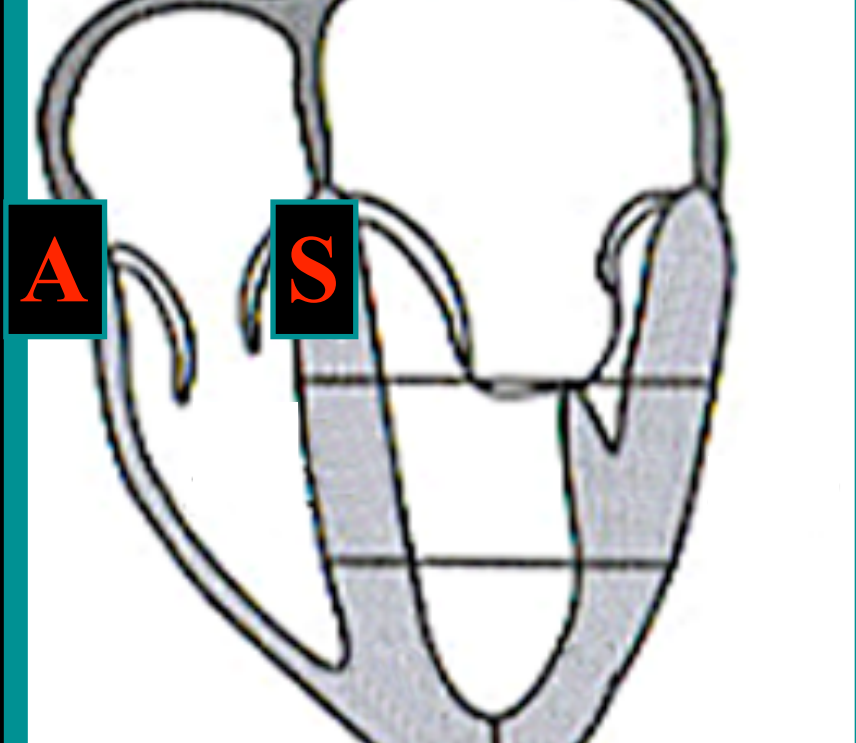

ME 5 Chamber View

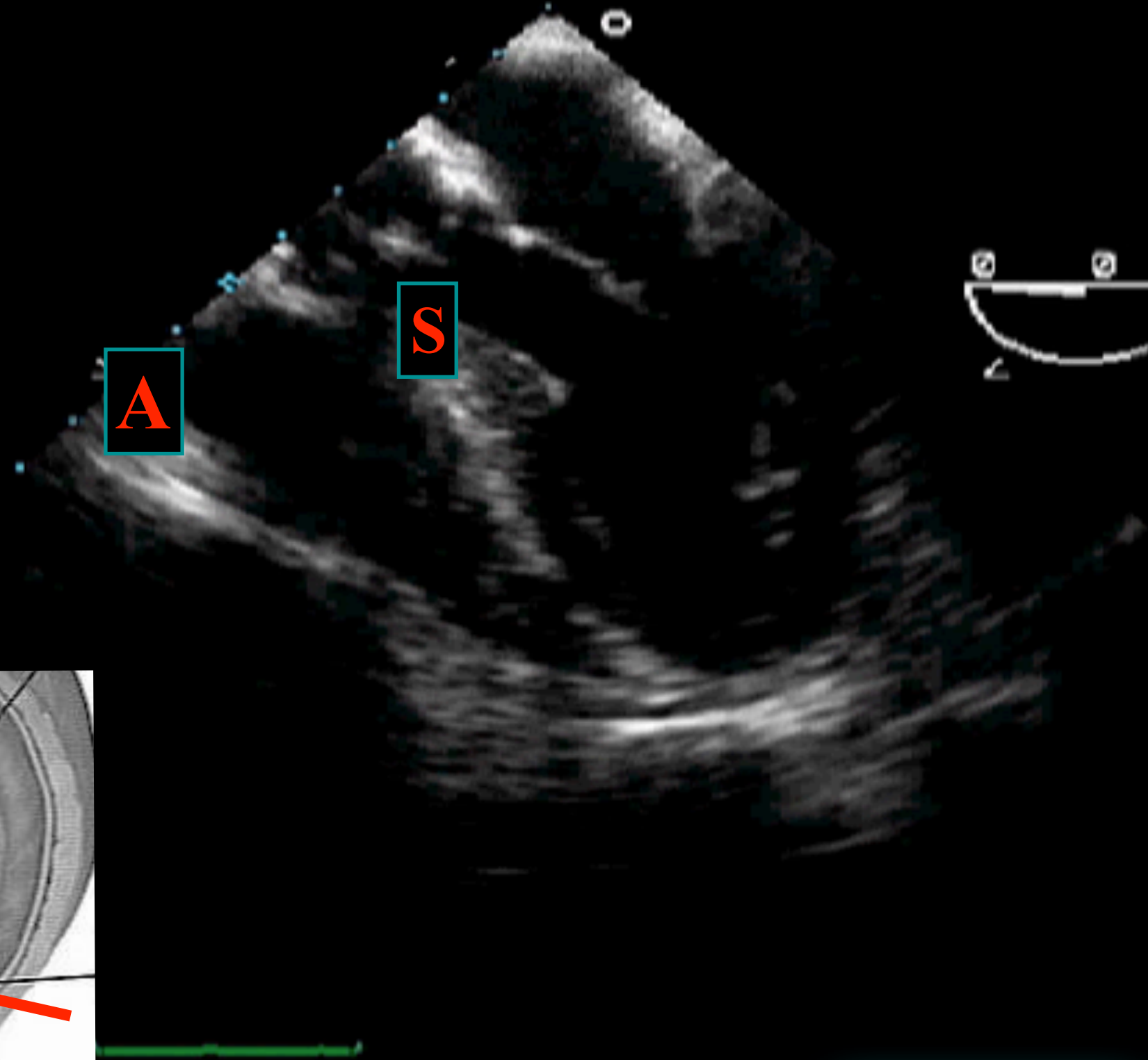

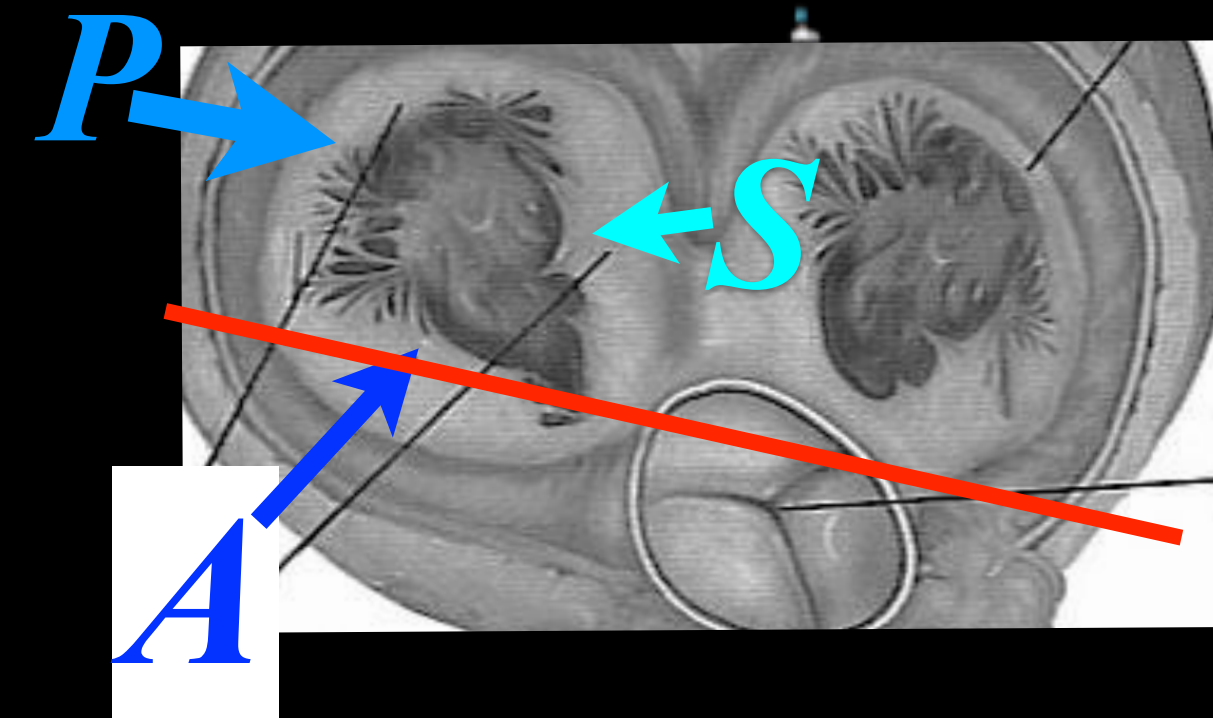

Mid Esophageal
RV Inflow/Outflow

60 - 90°

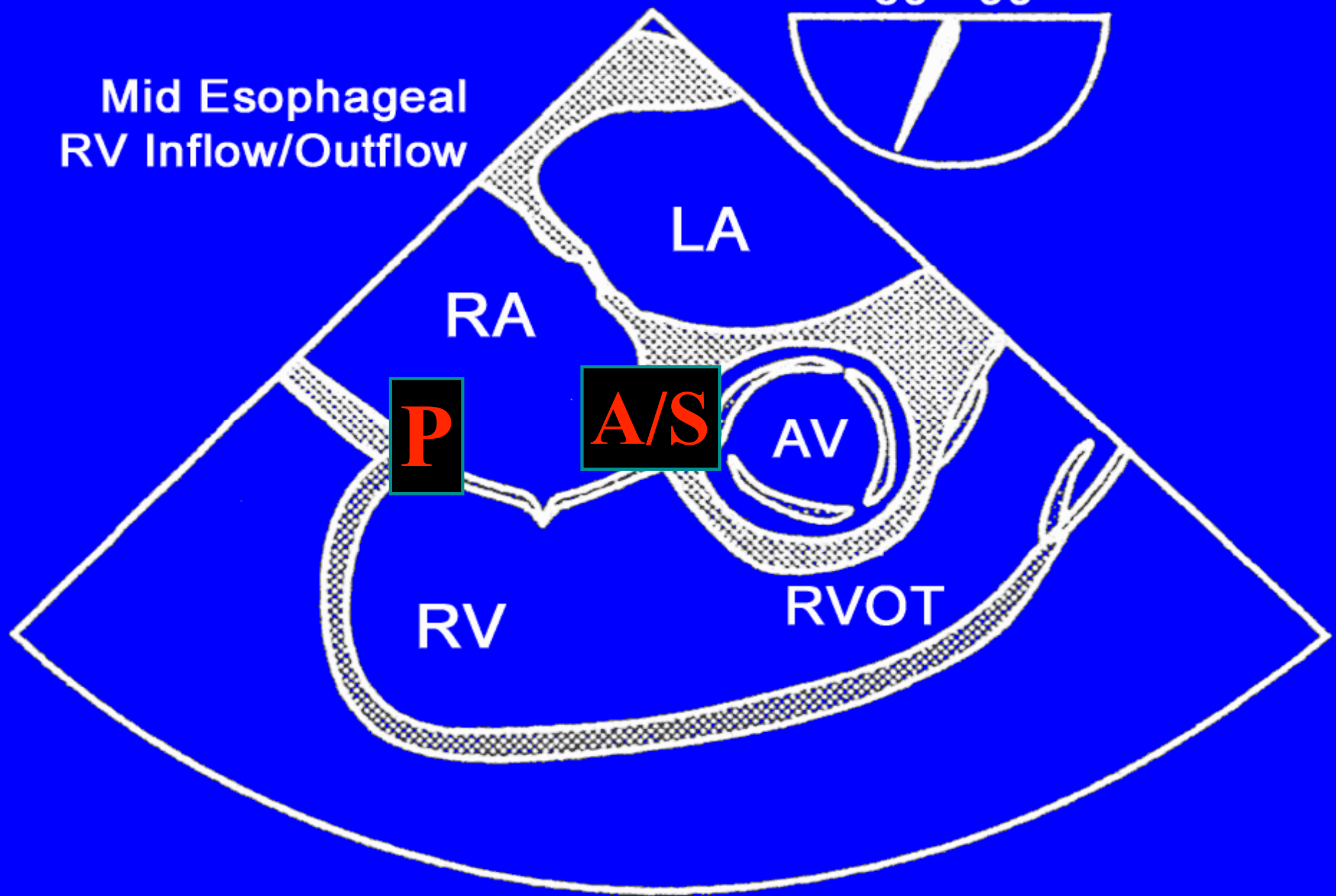

ME RV Inflow Outflow

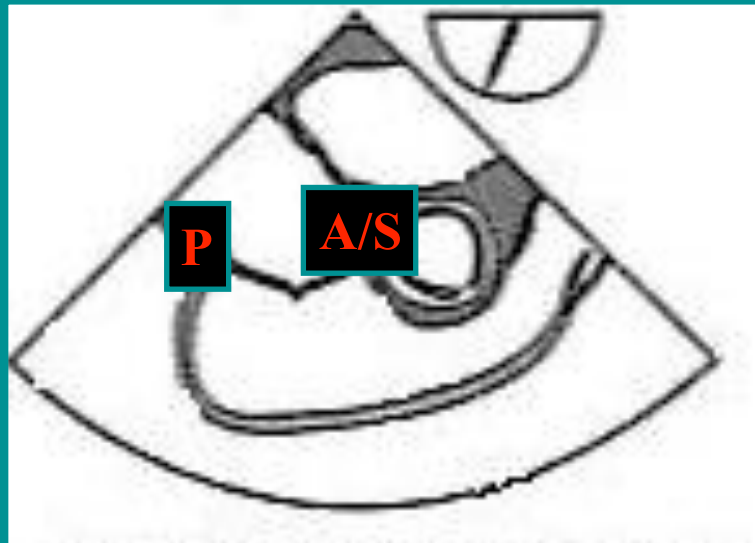

ME RV Inflow Outflow





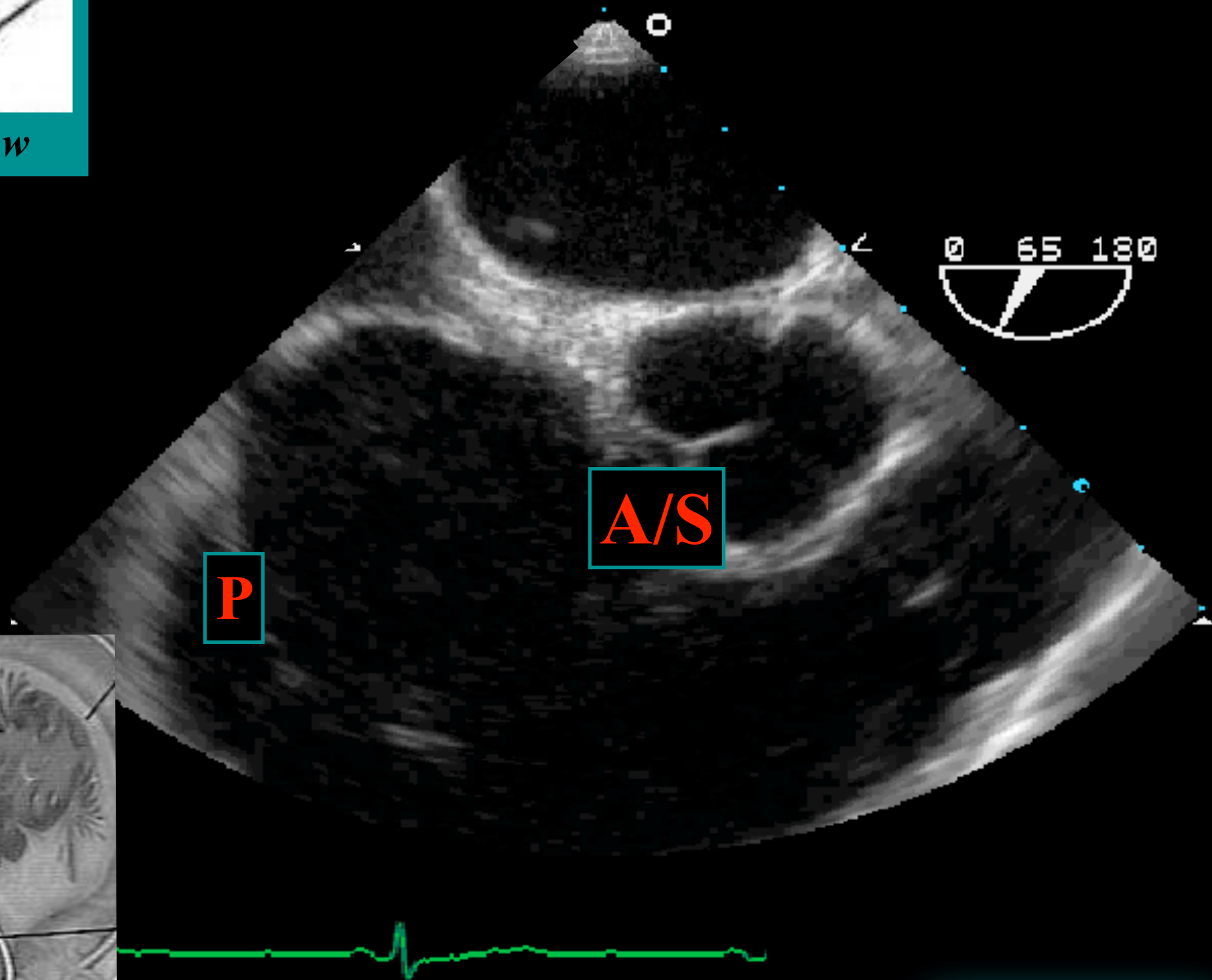

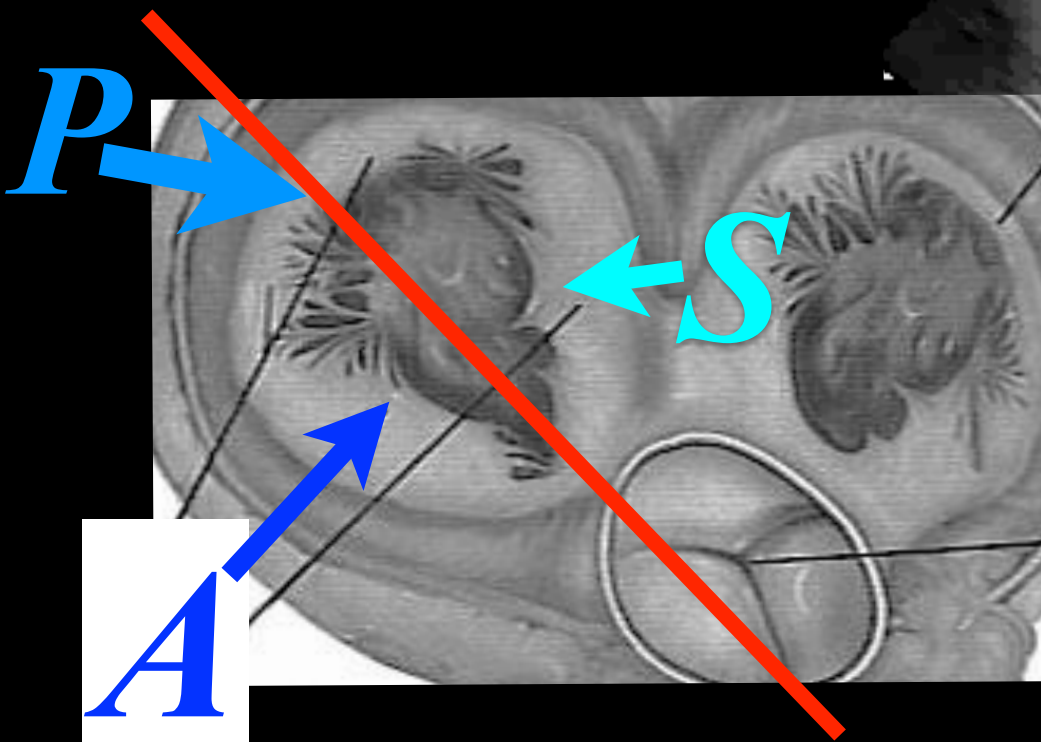

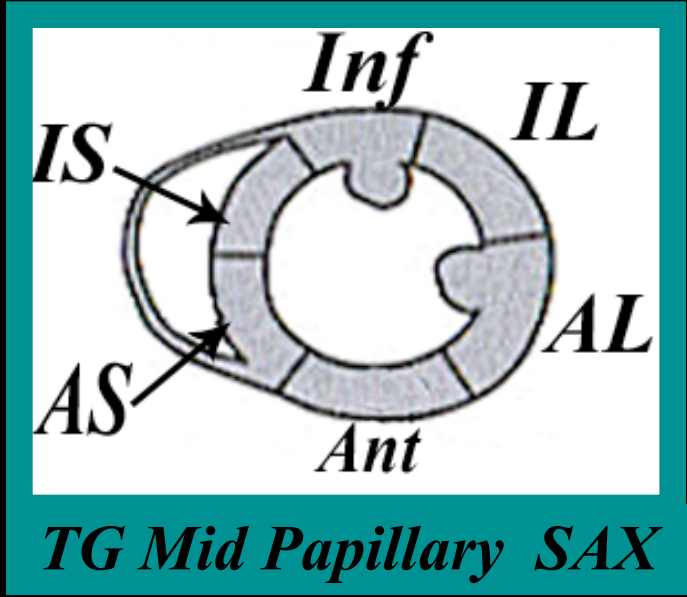

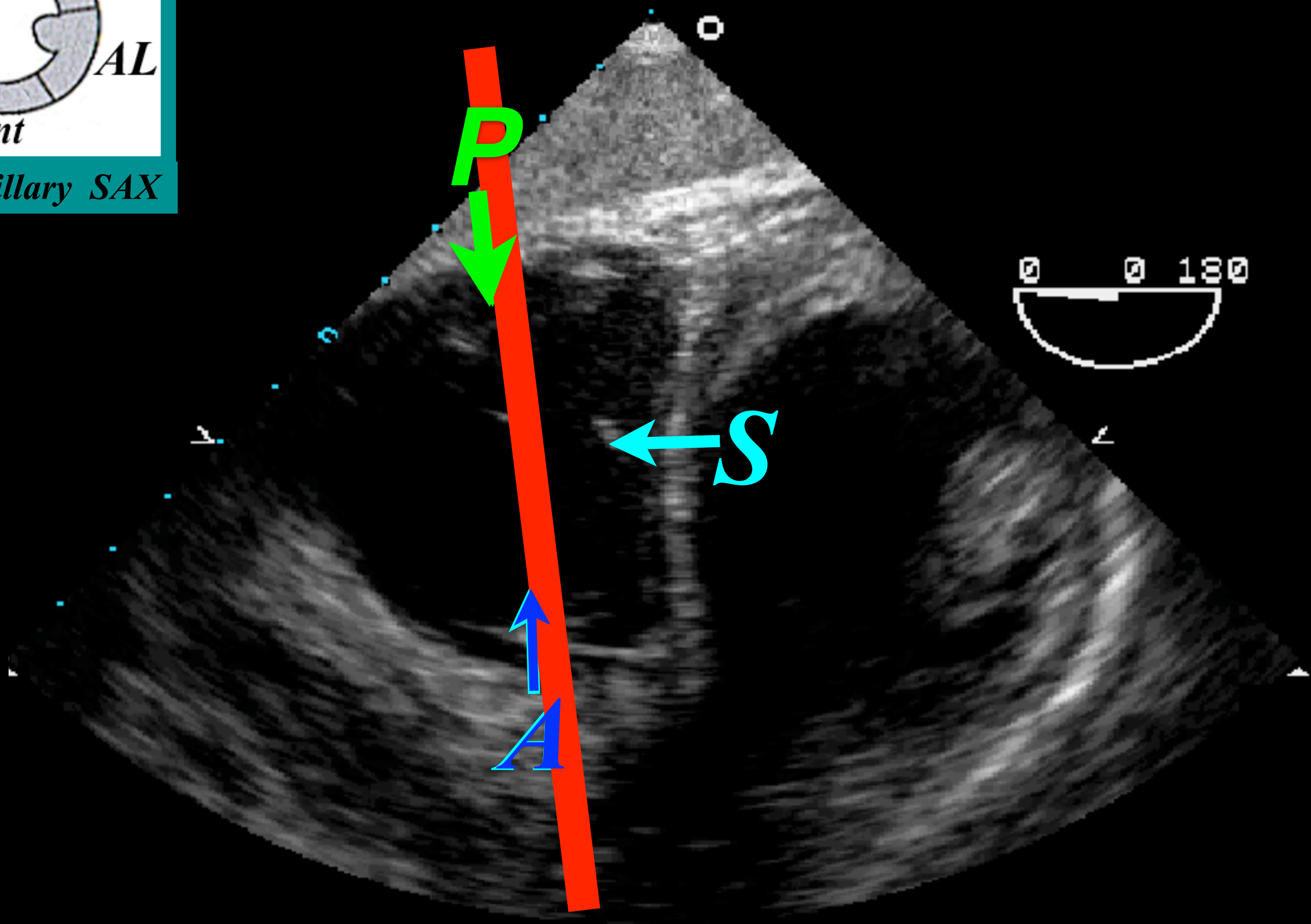

TG RV Views



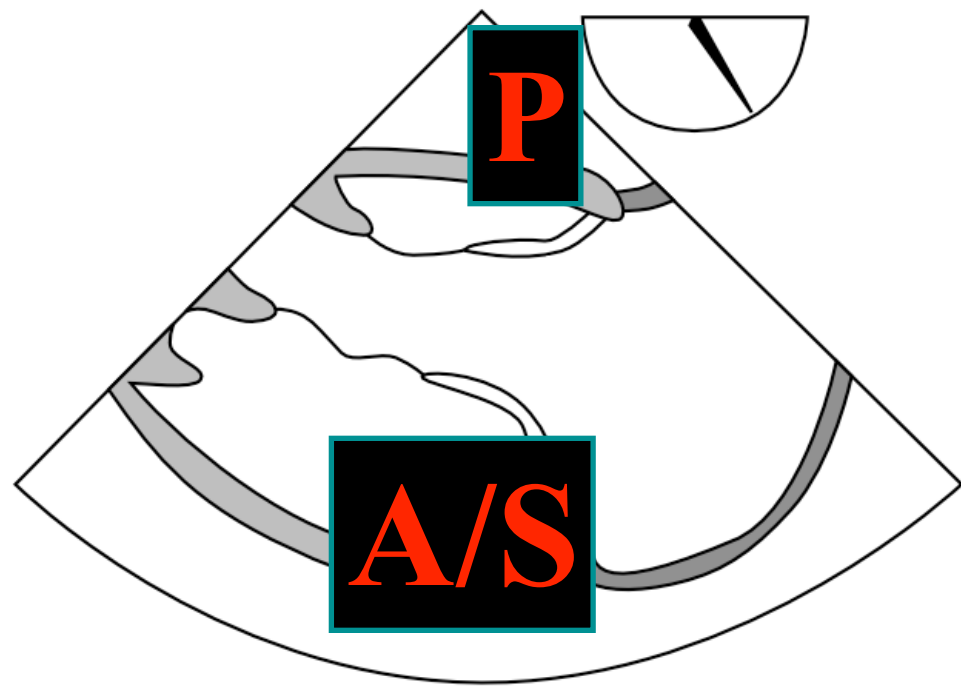

TG RV inflow view

