

Echo Assessment of Diastolic Function

Left ventricular (LV) diastolic function can be evaluated invasively and noninvasively. Invasive measures of diastolic function include the peak instantaneous rate of LV pressure decline ($-dP/dt$), the time constant of LV relaxation (τ), and the stiffness modulus(1). Although echocardiography does not directly measure these parameters, echocardiography is the most practical routine clinical approach for evaluating LV diastolic function given clinical and experimental evidence supporting its use as well as its safety, versatility, and portability(1,2). During this lecture we will discuss the following metrics of diastolic function: transmitral pulsed-wave Doppler analysis, pulmonary venous pulsed-wave Doppler analysis, transmitral color m-mode flow propagation velocity (V_p) and tissue Doppler annular early and late diastolic velocities.

Transmitral Pulsed-Wave Doppler Analysis of Diastolic Inflow

The midesophageal 4-chamber view is used for Pulsed-wave (PW) Doppler analysis of mitral inflow velocities to assess left ventricular (LV) filling(1). Color flow imaging may be helpful for optimal alignment of the Doppler beam, particularly in the setting of LV dilation(1). Some authors advocate for initially performing CW Doppler prior to PW Doppler to assess peak E (early diastolic) and A (late diastolic) velocities to ensure that maximal velocities are obtained. Using PW Doppler, from a midesophageal 4-chamber view a 1-mm to 3-mm sample volume is then placed between the **mitral leaflet tips** during diastole to record a crisp spectral Doppler velocity profile (fig1). Spectral gain and wall filter settings is important to clearly display the onset and cessation of transmitral inflow. An adequate transmitral spectral Doppler profile may be obtained in most

Echo Assessment of Diastolic Function

patients. Velocity recordings should initially be obtained at sweep speeds of 25 to 50 mm/s for the evaluation of respiratory variation of flow velocities, as seen in patients with pulmonary or pericardial disease. If significant variation is not present, the sweep speed is increased to 100 mm/s, and averaged over 3 consecutive cardiac cycles (3).

The following measurements are made (3):

- Peak early filling (E-wave) velocity
- Peak late filling (A-wave) velocity
- E/A ratio
- Deceleration time (DT) of the early filling velocity
- Isovolumetric (Isovolemic) relaxation time (IVRT)

Other less common (secondary measurements) include:

- A-wave duration (A-dur) (sample volume at annulus)
- A-wave velocity time integral (VTI) (sample volume at the annulus)
- Total mitral inflow VTI for calculation of the atrial filling fraction (sample volume at the level of the MV annulus)

The IVRT is obtained from a deep transgastric long axis view by using a CW Doppler beam in the LV outflow tract to simultaneously display the end of aortic ejection and the onset of mitral inflow. Age must be considered when defining normal values of mitral inflow velocities and time intervals. Slightly different normal values may be found in multiple texts and articles, but the most recent guidelines (1,3) represents the best source for these values.

Transmitral inflow patterns are primarily recognized based on IVRT, E/A ratio and DT.

These patterns include (figure 2) (3):

- Normal (Normal IVRT, E/A >1, normal DT)
- Impaired relaxation (Prolonged IVRT, E/A < 1, Prolonged DT)
- Pseudonormal (Normal IVRT, E/A and DT look normal)

Echo Assessment of Diastolic Function

- Restrictive (Short IVRT, $E/A \gg 1$, Decreased (short) DT)

The distinction between pseudonormal and normal diastolic function requires measuring other parameters of LV diastolic function, as these may not be distinguished by transmitral inflow patterns alone.

There are multiple determinants of LV diastolic function and transmitral inflow.

Although this is an oversimplification, two parameters help determine transmitral filling:

1. Active LV relaxation, and
2. LV compliance (which determines LA pressure)

LV relaxation is an active energy dependent process. With the onset of diastolic dysfunction, relaxation is impaired or delayed and an impaired relaxation pattern develops with $E/A < 1$, DT prolonged (Fig 2). As diastolic function worsens LV relaxation is further impaired and there is a progression of filling patterns as follows: Impaired relaxation → pseudonormal → restrictive. The pseudonormal and restrictive patterns result because the impaired relaxation (which tends to prolong IVRT, and DT and decrease E/A) is overwhelmed by increased left atrial pressures, which tend to shorten IVRT, and DT and increase E/A . With the initial impaired relaxation pattern the LV fails to generate adequate diastolic suction and therefore the IVRT is prolonged (takes a longer time to pop open the MV) and after the MV opens the decreased suction generated causes a low peak E velocity and a prolonged DT (takes a long time for early filling due to decreased suction from impairment of the active energy dependant relaxation). Given the decreased volume of flow during early filling, the LA is relatively full at the time of LA contraction and thus the A wave is larger (larger Peak A wave velocity, A wave VTI, prolonged A wave duration) relative to the E wave ($E/A < 1$). With

Echo Assessment of Diastolic Function

continued worsening of diastolic function LV compliance decreases. Active relaxation is still impaired, but the decreased LV compliance results in elevated left atrial pressures. The pseudonormal and restrictive patterns result because the impaired relaxation (which tends to prolong IVRT, and DT and decrease E/A) is overwhelmed by increased left atrial pressures, which tend to shorten IVRT, and DT and increase E/A. (figure 2).

Transmitral inflow velocities are influenced by loading conditions, and rhythm disturbances including: sinus tachycardia, conduction system disease, and arrhythmias. Sinus tachycardia and first-degree AV block may cause partial or complete fusion of the E and A waves.

Key Points regarding Transmitral PW Doppler according to EAE/ASE (1)

- “(1) PW Doppler is performed in the ME 4-chamber view.
- (2) A 1-mm to 3-mm sample volume is then placed between the mitral leaflet tips
- (3) Primary measurements include peak E and A velocities, E/A ratio, DT, and IVRT.
- (4) Mitral inflow patterns include normal, impaired LV relaxation, Pseudonormal, and restrictive LV filling (fig 2).
- (5) In patients with dilated cardiomyopathies, filling patterns correlate better with filling pressures, functional class, and prognosis than LV EF.
- (6) In patients with coronary artery disease and those with hypertrophic cardiomyopathy in whom the LV EFs are $\geq 50\%$, mitral velocities correlate poorly with hemodynamics.”

Echo Assessment of Diastolic Function

The pulsed-wave Doppler pulmonary venous flow waves are identified as follows:

- *Systolic wave (S-wave),*
- *Diastolic wave (D-wave)*
- *Atrial wave (PV A-wave) = Atrial reversal wave (PV AR-wave)*

Note: A = atrial contraction, S = systole, D = diastole.

If one were to look for the corresponding left atrial pressure (LAP) tracing components you will notice that anything that increases LA pressure will decrease flow through the pulmonary veins to the LA.

Conversely, anything that decreases LAP will increase flow to the LA.

Below is a list of the LAP adjacent to its corresponding pulmonary venous flow (PV) wave (figure 4):

LAP A-wave → PV A-wave

LAP X-descent → PV S-wave

LAP V-wave → PV decline in velocity between S and D waves

LAP Y-descent → PV D-wave

Notice as LAP increases, flow into the LA decreases and in some cases reverses (A wave = AR wave = Atrial Reversal wave).

Notice there are two components to the pulmonary venous S wave: S1 and S2.

The following are factors that influence the **maximum velocity and timing** of these two

Echo Assessment of Diastolic Function

waves:

S1:

1. Atrial relaxation in early systole

S2:

1. Right ventricular stroke volume

2. Left Atrial Compliance

3. Descent of the mitral valve annulus which lowers LA pressure

The following cardiac disorders result in changes to the pulmonary venous flow pulsed-wave Doppler spectral profile:

Elevated left atrial pressure (LAP) from decreased LV compliance as might be seen with pseudonormal or restrictive diastolic dysfunction: $S < D$, PV A-wave duration $>$ transmitral A-wave duration (AR duration – A duration $>$ 30 ms).

Mitral insufficiency \rightarrow blunting or reversal of S wave (reversal \rightarrow severe MR)

Large PV A-wave is seen with: Mitral Stenosis (MS) and complete heart block (CHB). There are no valves in the pulmonary veins, so when the left atrium contracts there will be forward flow into the left ventricle and retrograde flow into the pulmonary veins creating the pulmonary venous A-wave (PV A-wave = Atrial Reversal wave = AR wave). With MS there is obstruction to forward flow through the stenotic mitral valve and therefore a predominance of retrograde pulmonary venous flow with atrial contraction.

Echo Assessment of Diastolic Function

CHB can be thought of as the worst MS ever, as the valve is closed when atrial contraction occurs resulting in a large PV A-wave from retrograde pulmonary venous flow. Decreased LV compliance (pseudonormal and restrictive diastolic dysfunction) also may cause a large PV A-wave. With restrictive diastolic dysfunction there is sometimes not a large A-wave and this is thought to be because there is left atrial mechanical failure and the atrium no longer has the ability to generate significant forward or retrograde flow.

Key Points regarding PV PW Doppler according to EAE/ASE (1):

“(1) PW Doppler of pulmonary venous flow is performed in the ME 4-chamber view.

(2) A 2-mm to 3-mm sample volume is placed .0.5 cm into the pulmonary vein for optimal recording of the spectral waveforms.

(3) Measurements include peak S and D velocities, the S/D ratio, systolic filling fraction, and peak Ar velocity in late diastole. Another measurement is the time difference between Ar duration and mitral A-wave duration (Ar - A).

(4) With increased LVEDP, Ar velocity and duration increase, as well as the (Ar - A) duration.

(5) In patients with depressed EFs, reduced systolic filling fractions (< 40%) are related to decreased LA compliance and increased mean LA pressure.”

Echo Assessment of Diastolic Function

Color M-Mode Flow Propagation Velocity (Vp)

In the perioperative setting the Vp slope method(1,4,5) appears to have the least variability(6). Acquisition via transesophageal echocardiography (TEE) is performed with the ME 4-chamber view and with transthoracic echocardiography (TTE) it is performed with the apical 4-chamber view. In both, color flow Doppler with a narrow sector angle and gain adjusted to avoid noise is utilized with an M-mode scan line placed through the center of the LV inflow column from the mitral valve to the LV apex (1,3). The color scale baseline is adjusted so that the central highest velocity jet is blue. Vp is measured as the slope of the first aliasing velocity during early transmitral filling as measured from the mitral valve plane to 4 cm distally into the LV cavity(1,5). Alternatively the slope of the transition from no color to color can be measured(4). Normal Vp is 45-50 cm/sec (1,5,7). Similar to the pulse-wave Doppler transmitral inflow velocities, there is an early wave and a late atrial contraction wave (1). With normal diastolic function, the early filling wave propagates rapidly toward the apex and is driven by the pressure gradient from the LV base to apex(1,8). This suction force results from energy-dependant active LV relaxation. With diastolic dysfunction, from ischemia or heart failure, there is slowing of mitral-to-apical flow propagation consistent with a reduction of apical suction (1,4,9,10). However, in clinical practice evaluation and interpretation of intraventricular filling is complicated by the multitude of variables that determine intraventricular flow(1). Despite the multiple variables affecting flow, the slowing of mitral-to-apical flow propagation by color M-mode Doppler has proved to be

Echo Assessment of Diastolic Function

a semiquantitative marker of LV diastolic dysfunction(1). In addition, the ratio of the peak early transmitral inflow velocity (E) to Vp (E/Vp) can be used to predict LV filling pressures (1,5). In patients with decreased systolic function (decreased LVEF) an E/Vp \geq 2.5 predicts a PCWP \geq 15 (1,11). However, in patients with normal systolic function (normal LVEF) LV filling pressures can not be predicted by E/Vp (11). Also patients with elevated filling pressures but a normal LVEF, and normal LV volumes can have an erroneously normal Vp (12) (11,13,14). In addition, preload has been shown to have a positive influence on Vp in patients with normal and depressed LVEF(1,13,15).

Key Points regarding Vp according to the EAE/ASE (1)

- “1. Acquisition is performed in the 4-chamber view, using color flow Doppler imaging.
2. The M-mode scan line is placed through the center of the LV inflow blood column from the mitral valve to the apex, with baseline shift to the color scale so the central highest velocity jet is blue.
3. Vp is measured as the slope of the first aliasing velocity during early filling, measured from the mitral valve plane to 4 cm distally into the LV cavity, or the slope of the transition from no color to color.
4. Vp \geq 45-50 cm/s is considered normal.
5. In most patients with depressed EFs, Vp is reduced, and

Echo Assessment of Diastolic Function

should other Doppler indices appear inconclusive, an E/Vp ratio ≥ 2.5 predicts PCWP ≥ 15 mm Hg with reasonable accuracy.

6. Patients with normal LV volumes and EFs but elevated filling pressures can have misleadingly normal Vp.”

Mitral Annular Tissue Doppler Early (Em) and Late (Am) Diastolic Velocities (1,16):

Pulse wave (PW) Doppler tissue imaging (DTI) is performed with TEE in the ME-4-chamber view and with TTE in the apical views, which allow acquisition of mitral annular velocities (1,17). The sample volume should be placed at or 1 cm within the septal and lateral insertion sites of the mitral leaflets and adjusted as necessary (usually 5-10 mm) to cover the longitudinal excursion of the mitral annulus in both systole and diastole (1). DTI velocities have higher amplitude and lower peak velocities when compared with transmitral inflow velocities. Spectral gain settings can be manually optimized for DTI, but most current ultrasound systems have tissue Doppler presets for the proper velocity scale and Doppler wall filter settings (1). Usually the velocity scale should be set at about 10-20 cm/s above the zero-velocity baseline (1). Given the angle dependence of all Doppler measurements, minimal angulation (< 20 degrees) should be present between the ultrasound beam and the place of cardiac motion (16). Regardless of the 2D image quality, DTI waveforms can be obtained in nearly all patients ($>95\%$). The recommended sweep speed is 50-100 mm/s at end expiration and measurements should reflect the average of ≥ 3 cardiac cycles (1). Primary measurements included systolic (S), early diastolic (e'), and late diastolic velocities (a') (figure 5) (18). Early diastolic annular tissue velocity has been expressed as Ea, Em, E' and e', in this syllabus we will use e' and E' (1). Peak velocities alone are all that needs to be measured, as E' deceleration time,

Echo Assessment of Diastolic Function

acceleration rates and deceleration rates, do not contain incremental information and need not be performed (1,19).

E' has been shown to have a significant association with LV relaxation in human and animal studies (1,20-24). E' is related to LV diastolic properties, such as elastic recoil and relaxation, regardless of filling pressures or systolic function but E' is also influenced by systolic function, preload, and LV minimal pressure (1,16,25). E' changes in the same direction as preload in patients with normal diastolic function(16). This effect is less pronounced in ventricles with impaired relaxation where E' remains decreased regardless of changes in preload (16,21,26,27). Thus E' is relatively preload independent in sick patients, (those with significant diastolic dysfunction) including most of the patients presenting for cardiac surgery.

The time interval between the QRS complex and the E' onset is prolonged with impaired LV relaxation and can provide incremental information in special patient populations (1). Given the influence of regional function on tissue velocities and intervals, it is recommended to acquire and measure tissue Doppler signals at least at the septal and lateral sides of the mitral annulus and calculate their average, for assessment of global LV diastolic function (1,2,11,28).

Once transmitral inflow PW flow, annular velocities and time intervals are acquired, it is possible to compute additional time intervals and ratios (1,16). Important ratios include: E/e' , E'/A' and $IVRT/T_{E-e}$. The ratio E/e' , has been shown to help estimate LV filling pressures in patients with LV diastolic dysfunction (18). An $E/e' > 12-15$ is consistent with elevated LV filling pressures (2,18). In addition, E/e' has been shown to be a marker of severe cardiac disease. In a recent study of 205 patients an E/e' ratio ≥ 8

Echo Assessment of Diastolic Function

was shown to be associated with increased intensive care unit length of stay (ICU-LOS) $P = 0.037$) and need for inotropic support ($P = 0.002$) (29). These results were seen after making adjustments to account for other predictors (female gender, hypotension, diabetes, history of myocardial infarction, emergency surgery, renal failure, procedure type, and length of aortic cross-clamp time) thereby implicating E/e' as a serious prognostic indicator (29,30). The T_{E-e} interval is the time interval between the QRS complex and the onset of the mitral E velocity subtracted from the time interval between the QRS complex and the e' onset (1). The T_{E-e} interval is prolonged with diastolic dysfunction, and animal and human studies have shown it to be strongly dependent on the time constant of LV relaxation (τ) and minimal LV pressure (1,31,32). Technically, it is essential to match the RR intervals for measuring both time intervals (time to E and time to e') and to optimize the Doppler gain and filter settings, because higher gain and filter settings interfere with correct identification of the onset of e' (1).

The main hemodynamic determinants of a' include: LA systolic function and LVEDP. An increase in LA contractility leads to an increase in a' , and an increase in LVEDP leads to a decrease in a' (1,19). Normal values for DTI-derived velocities are influenced by age, similar to other indices of LV diastolic function, but an $e' < 8$ cm/sec is generally considered low (1,2). With age e' decreases, a' increases and E/e' increases (1,33).

Clinical Application of DTI(1,16):

DTI mitral annular velocities assist in the evaluation of LV relaxation, and E/e' can be used to estimate LV filling pressures (1,2). Reliable conclusions require consideration of multiple factors such as patient age, coexisting cardiovascular disease and other

Echo Assessment of Diastolic Function

echocardiographic abnormalities. Thus e' and E/e' should not be used in isolation. It is also important to use the average of e' obtained from the septal and lateral sides of the mitral annulus over several cardiac cycles. Skubas et al. (16) suggest utilizing the lateral mitral annulus e' in the E/e' ratio for estimating filling pressures because the lateral mitral annulus is rarely involved in ischemic disease and e' measurements at this location will usually reflect LV relaxation. An $E/e' < 8$ indicates normal filling pressures and $E/e' > 12-15$ indicates elevated filling pressures. The mean pulmonary capillary wedge pressure can be estimated by the following formula: $\text{mean PCWP} = (1.3 \times E/e') + 2$ (1,16).

Technical limitations to DTI include factors such as angle dependence, proper sample size, gain, and Doppler filter settings. In addition, there are a number of clinical settings in which e' and E/e' are misleading. In normal subjects e' velocity is positively related to preload and E/e' can not be used to estimate filling pressures (1). E' is also significantly reduced in patients with significant mitral annular calcification, surgical rings, mitral stenosis and prosthetic mitral valves(1). E' is increased in patients with moderate to severe MR and normal LV relaxation due to increased flow across the MV. E/e' should not be used in these patients, but the isovolumetric relaxation time to T_{E-e} ratio (IVRT/T_{E-e}) can be applied (an $\text{IVRT}/T_{E-e} < 2$ is consistent with increased filling pressures) (1,31,34). Patients with constrictive pericarditis usually have elevated e' due to preserved LV longitudinal expansion compensating for limited lateral and anteroposterior diastolic excursion. Lateral e' may be less than septal e' in this condition and the E/e' should not be used to estimate filling pressures(1). However, a normal e' in the setting of restrictive transmitral inflow velocities can help distinguish constrictive pericarditis from restrictive diastolic dysfunction due to an infiltrative restrictive

Echo Assessment of Diastolic Function

cardiomyopathy (35).

Key Points regarding DTI according to the EAE/ASE (1)

- “(1) PW DTI is performed in the ME-4 Chamber view
- (2) The sample volume should be positioned at or 1 cm within the septal and lateral insertion sites of the mitral leaflets.
- (3) It is recommended that spectral recordings be obtained at a sweep speed of 50 to 100 mm/s at end-expiration and that measurements should reflect the average of ≥ 3 consecutive cardiac cycles.
- (4) Primary measurements include the systolic and early (e') and late (a') diastolic velocities.
- (5) For the assessment of global LV diastolic function, it is recommended to acquire and measure tissue Doppler signals at least at the septal and lateral sides of the mitral annulus and their average.
- (6) In patients with cardiac disease, e' can be used to correct for the effect of LV relaxation on mitral E velocity, and the E/e' ratio can be applied for the prediction of LV filling pressures.
- (7) The E/e' ratio is not accurate as an index of filling pressures

Echo Assessment of Diastolic Function

in normal subjects or in patients with heavy annular calcification, mitral valve disease, and constrictive pericarditis. “

Addendum regarding perioperative TEE and diastolic function(36). Recently Swaminathan M, et. al. found that a simplified perioperative approach using the lateral mitral annular tissue Doppler e' measurement and the ratio of the transmitral pulsed-wave Doppler E peak velocity to the lateral mitral annular tissue Doppler peak early velocity ratio (E and E/e') can be used to predict survival. In summary: an $e' < 10$ cm/sec + $E/e' > 13$ predicted a significantly lower survival vs patients with an $e' > 10$ cm/sec in 905 patients undergoing CABG.

Echo Assessment of Diastolic Function

Figure 1: Transmitral Pulsed-Waved Doppler Spectral Profile

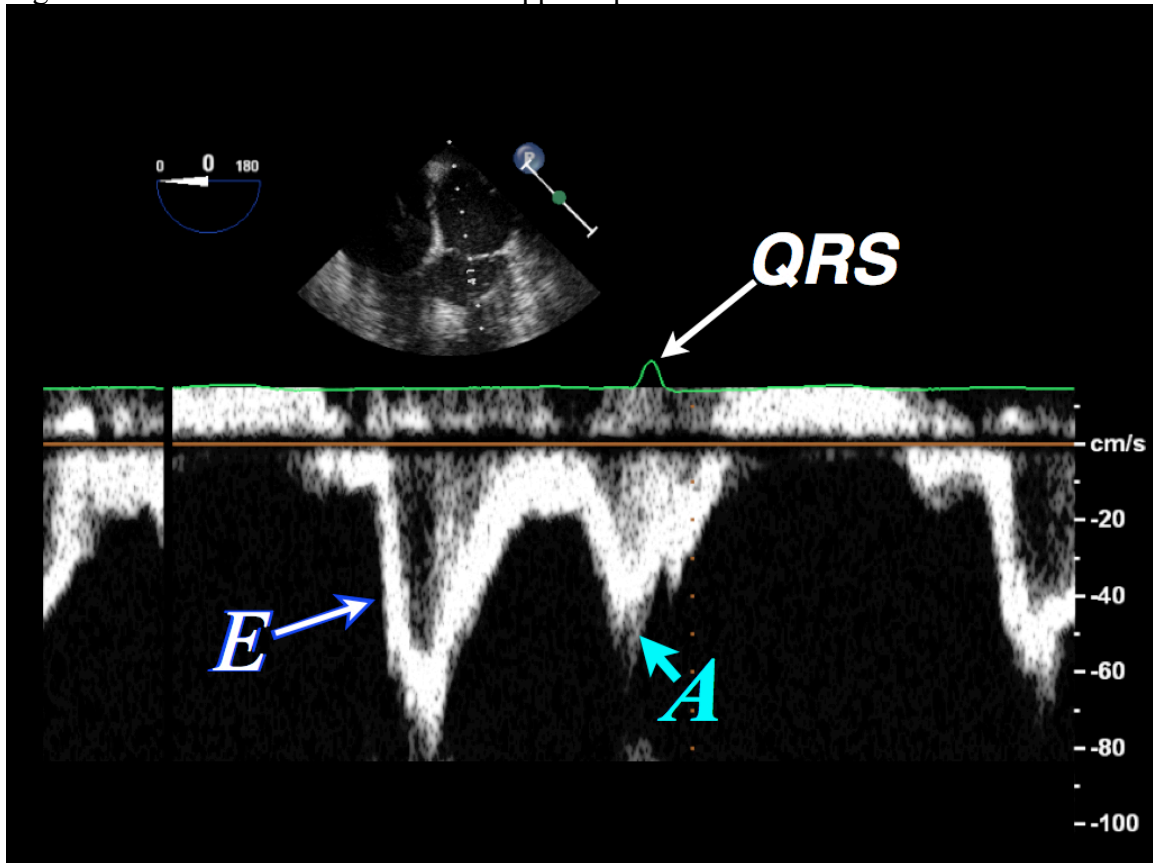

Figure 2: Transmitral Pulsed Wave Doppler Profiles

Echo Assessment of Diastolic Function



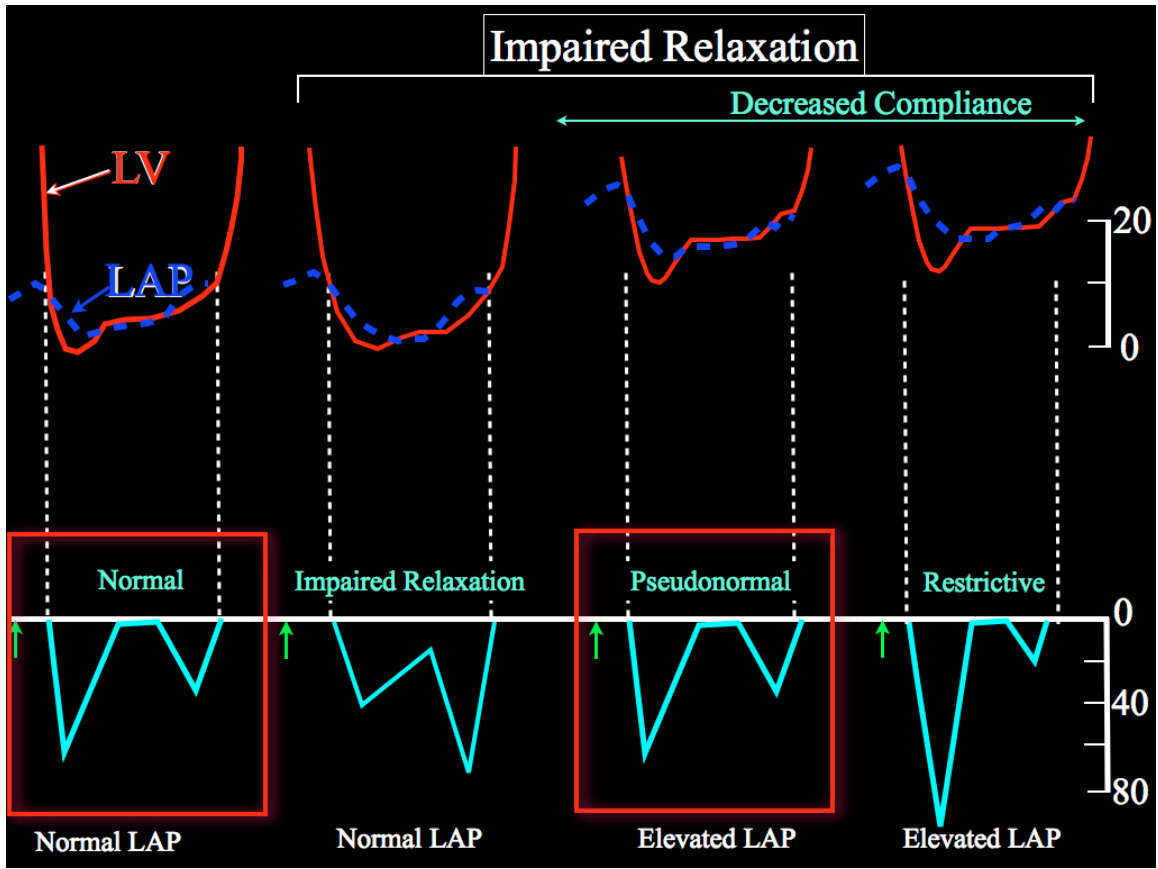

Echo Assessment of Diastolic Function

Figure 3 Pulmonary Venous Flow

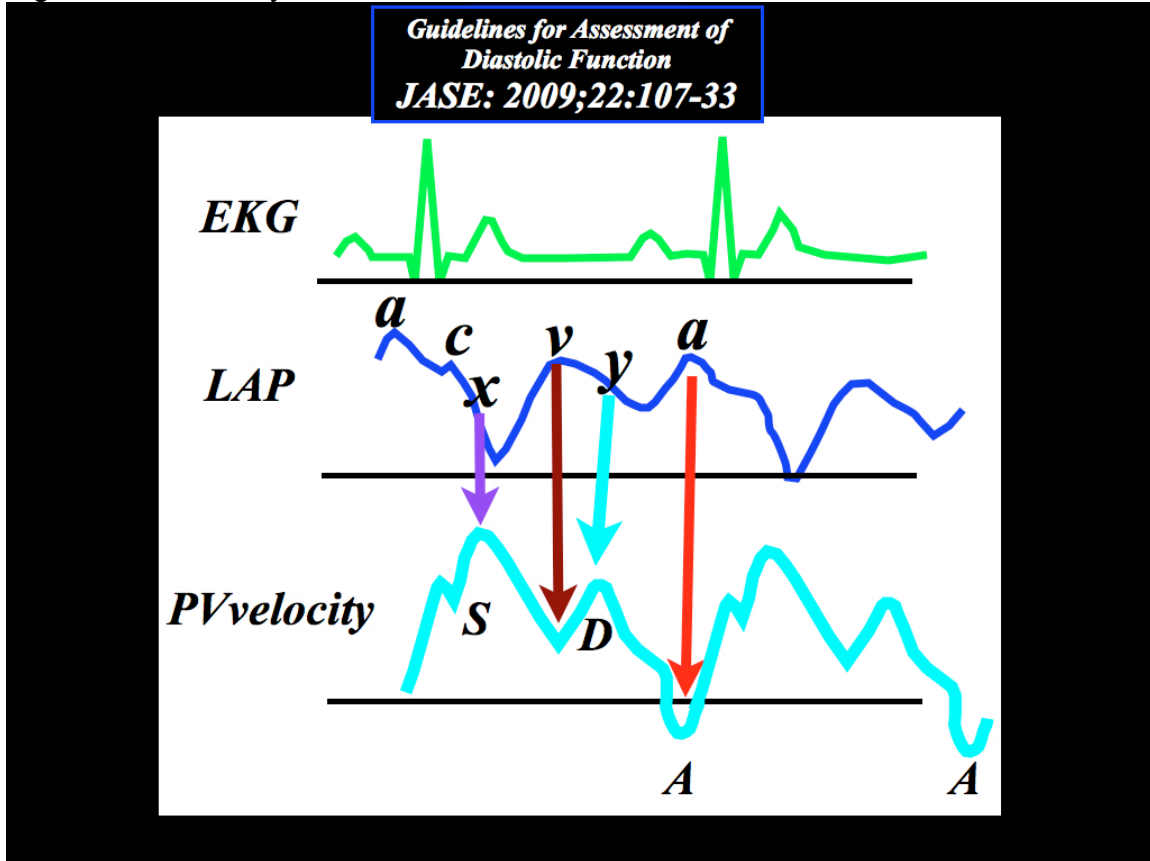

Figure 4: Pulmonary Venous Pulsed Wave Doppler

Echo Assessment of Diastolic Function



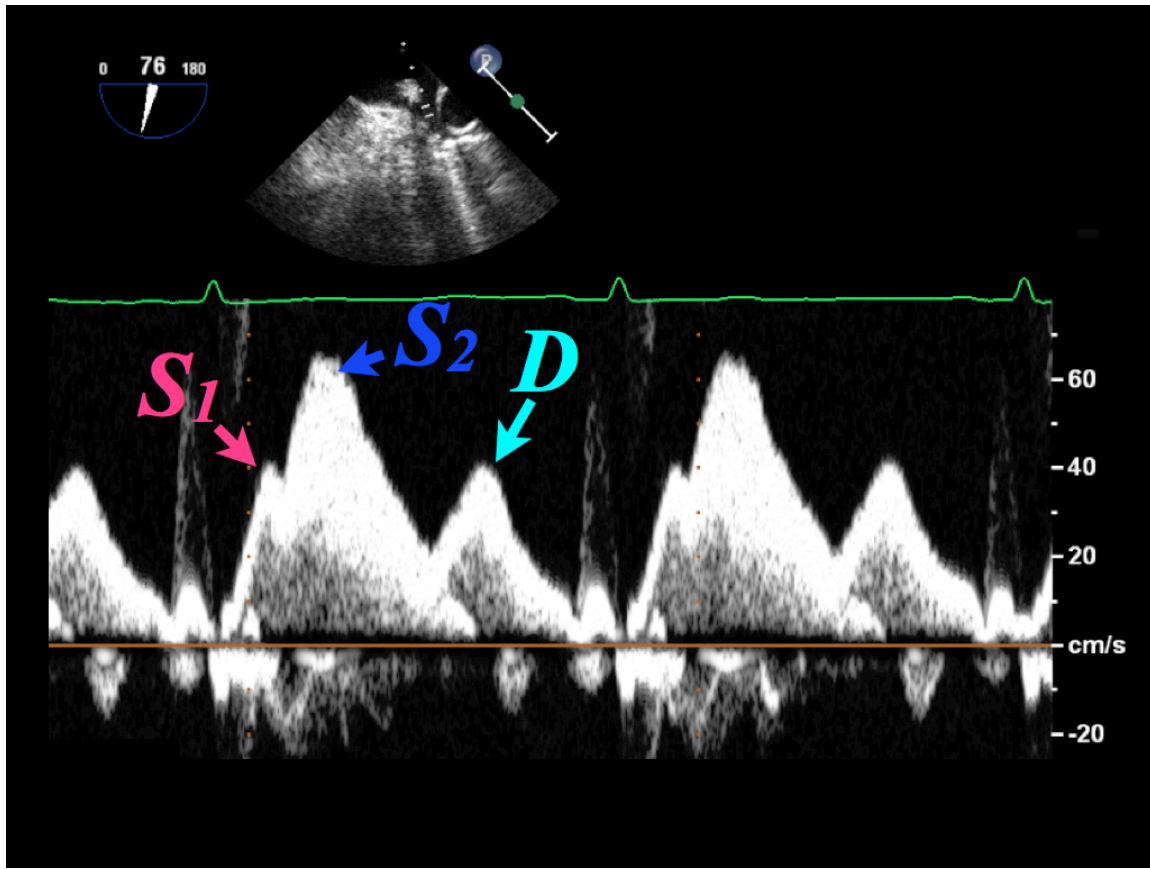

1. Nagueh SF, Appleton CP, Gillebert TC, Marino PN, Oh JK, Smiseth OA, Waggoner AD, Flachskampf FA, Pellikka PA, Evangelisa A. Recommendations for the evaluation of left ventricular diastolic function by echocardiography. *Eur J Echocardiogr* 2009;10:165-93.
2. Nagueh S. Echocardiographic evaluation of left ventricular diastolic function. In: Manning W ed. UPTODATE (wwwuptodate.com): UPTODATE.
3. Appleton CP, Jensen JL, Hatle LK, Oh JK. Doppler evaluation of left and right ventricular diastolic function: a technical guide for obtaining optimal flow velocity recordings. *J Am Soc Echocardiogr* 1997;10:271-92.
4. Brun P, Tribouilloy C, Duval AM, Iserin L, Meguira A, Pelle G, Dubois-Rande JL. Left ventricular flow propagation during early filling is related to wall relaxation: a color M-mode Doppler analysis. *J Am Coll Cardiol* 1992;20:420-32.
5. Garcia MJ, Ares MA, Asher C, Rodriguez L, Vandervoort P, Thomas JD. An index of early left ventricular filling that combined with pulsed Doppler peak E velocity may estimate capillary wedge pressure. *J Am Coll Cardiol* 1997;29:448-54.
6. Sessoms MW, Lisauskas J, Kovacs SJ. The left ventricular color M-mode Doppler flow propagation velocity V(p): in vivo comparison of alternative methods including physiologic implications. *J Am Soc Echocardiogr* 2002;15:339-48.
7. Takatsuji H, Mikami T, Urasawa K, Teranishi J, Onozuka H, Takagi C, Makita Y, Matsuo H, Kusuoka H, Kitabatake A. A new approach for evaluation of left ventricular diastolic function: spatial and temporal analysis of left ventricular

Echo Assessment of Diastolic Function

- filling flow propagation by color M-mode Doppler echocardiography. *J Am Coll Cardiol* 1996;27:365-71.
8. Courtois M, Kovacs SJ, Ludbrook PA. Physiological early diastolic intraventricular pressure gradient is lost during acute myocardial ischemia. *Circulation* 1990;81:1688-96.
 9. Steine K, Stugaard M, Smiseth OA. Mechanisms of retarded apical filling in acute ischemic left ventricular failure. *Circulation* 1999;99:2048-54.
 10. Stugaard M, Smiseth OA, Risoe C, Ihlen H. Intraventricular early diastolic filling during acute myocardial ischemia, assessment by multigated color m-mode Doppler echocardiography. *Circulation* 1993;88:2705-13.
 11. Rivas-Gotz C, Manolios M, Thohan V, Nagueh SF. Impact of left ventricular ejection fraction on estimation of left ventricular filling pressures using tissue Doppler and flow propagation velocity. *Am J Cardiol* 2003;91:780-4.
 12. Ohte N, Narita H, Akita S, Kurokawa K, Hayano J, Kimura G. Striking effect of left ventricular systolic performance on propagation velocity of left ventricular early diastolic filling flow. *J Am Soc Echocardiogr* 2001;14:1070-4.
 13. Troughton RW, Prior DL, Frampton CM, Nash PJ, Pereira JJ, Martin M, Fogarty A, Morehead AJ, Starling RC, Young JB, Thomas JD, Lauer MS, Klein AL. Usefulness of tissue doppler and color M-mode indexes of left ventricular diastolic function in predicting outcomes in systolic left ventricular heart failure (from the ADEPT study). *Am J Cardiol* 2005;96:257-62.
 14. Rovner A, de las Fuentes L, Waggoner AD, Memon N, Chohan R, Davila-Roman VG. Characterization of left ventricular diastolic function in hypertension by use of Doppler tissue imaging and color M-mode techniques. *J Am Soc Echocardiogr* 2006;19:872-9.
 15. Graham RJ, Gelman JS, Donelan L, Mottram PM, Peverill RE. Effect of preload reduction by haemodialysis on new indices of diastolic function. *Clin Sci (Lond)* 2003;105:499-506.
 16. Skubas N. Intraoperative Doppler tissue imaging is a valuable addition to cardiac anesthesiologists' armamentarium: a core review. *Anesth Analg* 2009;108:48-66.
 17. Waggoner AD, Bierig SM. Tissue Doppler imaging: a useful echocardiographic method for the cardiac sonographer to assess systolic and diastolic ventricular function. *J Am Soc Echocardiogr* 2001;14:1143-52.
 18. Nagueh SF, Middleton KJ, Kopelen HA, Zoghbi WA, Quinones MA. Doppler tissue imaging: a noninvasive technique for evaluation of left ventricular relaxation and estimation of filling pressures. *J Am Coll Cardiol* 1997;30:1527-33.
 19. Nagueh SF, Sun H, Kopelen HA, Middleton KJ, Khoury DS. Hemodynamic determinants of the mitral annulus diastolic velocities by tissue Doppler. *J Am Coll Cardiol* 2001;37:278-85.
 20. Vinereanu D, Florescu N, Sculthorpe N, Tweddel AC, Stephens MR, Fraser AG. Differentiation between pathologic and physiologic left ventricular hypertrophy by tissue Doppler assessment of long-axis function in patients with hypertrophic cardiomyopathy or systemic hypertension and in athletes. *Am J Cardiol* 2001;88:53-8.

Echo Assessment of Diastolic Function

21. Ha JW, Oh JK, Ommen SR, Ling LH, Tajik AJ. Diagnostic value of mitral annular velocity for constrictive pericarditis in the absence of respiratory variation in mitral inflow velocity. *J Am Soc Echocardiogr* 2002;15:1468-71.
22. Meluzin J, Spinarova L, Bakala J, Toman J, Krejci J, Hude P, Kara T, Soucek M. Pulsed Doppler tissue imaging of the velocity of tricuspid annular systolic motion; a new, rapid, and non-invasive method of evaluating right ventricular systolic function. *Eur Heart J* 2001;22:340-8.
23. Alam M, Wardell J, Andersson E, Samad BA, Nordlander R. Characteristics of mitral and tricuspid annular velocities determined by pulsed wave Doppler tissue imaging in healthy subjects. *J Am Soc Echocardiogr* 1999;12:618-28.
24. Nikitin NP, Witte KK, Thackray SD, de Silva R, Clark AL, Cleland JG. Longitudinal ventricular function: normal values of atrioventricular annular and myocardial velocities measured with quantitative two-dimensional color Doppler tissue imaging. *J Am Soc Echocardiogr* 2003;16:906-21.
25. Ommen SR, Nishimura RA, Appleton CP, Miller FA, Oh JK, Redfield MM, Tajik AJ. Clinical utility of Doppler echocardiography and tissue Doppler imaging in the estimation of left ventricular filling pressures: A comparative simultaneous Doppler-catheterization study. *Circulation* 2000;102:1788-94.
26. Firstenberg MS, Greenberg NL, Main ML, Drinko JK, Odabashian JA, Thomas JD, Garcia MJ. Determinants of diastolic myocardial tissue Doppler velocities: influences of relaxation and preload. *J Appl Physiol* 2001;90:299-307.
27. Ozdemir K, Altunkeser BB, Gok H, Icli A, Temizhan A. Analysis of the myocardial velocities in patients with mitral stenosis. *J Am Soc Echocardiogr* 2002;15:1472-8.
28. Nagueh SF, Rao L, Soto J, Middleton KJ, Khoury DS. Haemodynamic insights into the effects of ischaemia and cycle length on tissue Doppler-derived mitral annulus diastolic velocities. *Clin Sci (Lond)* 2004;106:147-54.
29. Groban L, Sanders DM, Houle TT, Antonio BL, Ntuen EC, Zvara DA, Kon ND, Kincaid EH. Prognostic value of tissue Doppler-Derived E/e' on early morbid events after cardiac surgery. *Echocardiography*;27:131-8.
30. Groban L, Kitzman DW. Diastolic function: a barometer for cardiovascular risk? *Anesthesiology*;112:1303-6.
31. Rivas-Gotz C, Khoury DS, Manolios M, Rao L, Kopelen HA, Nagueh SF. Time interval between onset of mitral inflow and onset of early diastolic velocity by tissue Doppler: a novel index of left ventricular relaxation: experimental studies and clinical application. *J Am Coll Cardiol* 2003;42:1463-70.
32. Hasegawa H, Little WC, Ohno M, Brucks S, Morimoto A, Cheng HJ, Cheng CP. Diastolic mitral annular velocity during the development of heart failure. *J Am Coll Cardiol* 2003;41:1590-7.
33. De Sutter J, De Backer J, Van de Veire N, Velghe A, De Buyzere M, Gillebert TC. Effects of age, gender, and left ventricular mass on septal mitral annulus velocity (E') and the ratio of transmitral early peak velocity to E' (E/E'). *Am J Cardiol* 2005;95:1020-3.
34. Diwan A, McCulloch M, Lawrie GM, Reardon MJ, Nagueh SF. Doppler estimation of left ventricular filling pressures in patients with mitral valve disease. *Circulation* 2005;111:3281-9.

Echo Assessment of Diastolic Function

35. Butz T, Faber L, Piper C, Langer C, Kottmann T, Schmidt HK, Wiemer M, Korfer R, Horstkotte D. [Constrictive pericarditis or restrictive cardiomyopathy? Echocardiographic tissue Doppler analysis]. Dtsch Med Wochenschr 2008;133:399-405.
36. Swaminathan M, Nicoara A, Phillips-Bute BG, Aeschlimann N, Milano CA, Mackensen GB, Podgoreanu MV, Velazquez EJ, Stafford-Smith M, Mathew JP. Utility of a simple algorithm to grade diastolic dysfunction and predict outcome after coronary artery bypass graft surgery. Ann Thorac Surg;91:1844-50.

Figure 5: Mitral Annular Tissue Doppler(1)

Echo Assessment of Diastolic Function

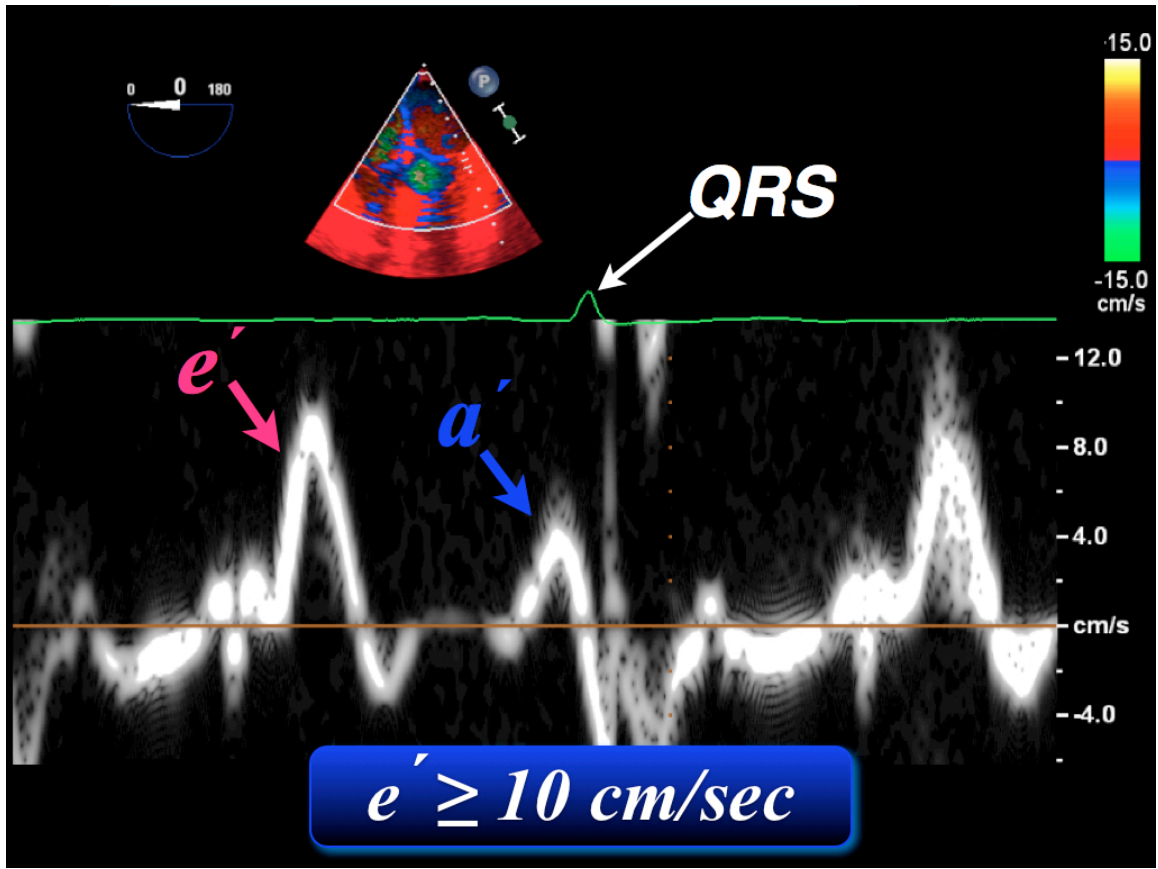

Figure 6: Color M-Mode Flow Propagation Velocity (Vp)

Echo Assessment of Diastolic Function

